

Editor

Roger J Hall

Commissioning Editor

Iain Simpson

Associate Editors

Adrian P Banning, Eric Butchart, Filippo Crea, David Crossman,
John L Gibbs, Bernard Jung, Andreas Mügge

US Associate Editor

Catherine M Otto
(Washington)

JournalScan Editor

Iqbal S Malik

Statistical Advisor

Ian Ford

Deputy Editor

David Lefroy

Series Editor, Education in Heart

Peter Mills

Managing Editor

Janet O'Flaherty

Technical Editor

John Weller

Editorial Assistants

Andy Fosberry
Stephanie Watkins

International Advisory Board

Gianni de Angelini (UK)
Fause Attie (Mexico)
Philip E G Aylward (Australia)
Gary Baxter (UK)
George A Beller (USA)
Martin R Bennett (UK)
Nicholas A Boon (UK)
Roger M Boyle (UK)
Paulo G Camici (UK)
Terry Campbell (Australia)
Alfred Cheng (Singapore)
Stuart M Cobbe (UK)
Lawrence S Cohen (USA)
Martin Cowie (UK)
Nicolas Danchin (France)
Henry J Dargie (UK)
Christopher Davidson (UK)
Mark A de Belder (UK)
Pim J de Feyter (Netherlands)
Carlo di Mario (UK)
Jean-Noel Fabiani (France)
Roberto Ferrari (Italy)
Peter J Fitzgerald (USA)
Keith A A Fox (UK)
D S Gambhir (India)
Clifford J Garratt (UK)
Marc H Gewillig (Belgium)
Sally Greaves (New Zealand)
Jorgen Fischer Hansen
(Denmark)
Axel Haverich (Germany)
Otto M Hess (Switzerland)
Gerd Heusch (Germany)
Pierre Jaïs (France)
Jean Kachaner (France)
Sanjiv Kaul (USA)
Bruce Keogh (UK)
Robert A Kloner (USA)
Cornelius Kluyt (Netherlands)

Michael Komajda (France)
S Krishnaswami (India)
C C Lang (Malaysia)
Herve LeMarec (France)
Janet M McComb (UK)
Bernard Meier (Switzerland)
R Gordon Murray (UK)
Dudley J Pennell (UK)
Shahbudin H Rahimtoolah (USA)
John Sanderson (Hong Kong)
Maurice E Sarano (USA)
Pinchas Sareli (South Africa)
James Scott (UK)
Ajay M Shah (UK)
Richard Schilling (UK)
Man Fai Shiu (UK)
Jordi Soler-Soler (Spain)
Giuseppe Specchia (Italy)
Martin St John Sutton (USA)
William G Stevenson (USA)
Kenneth M Taylor (UK)
Adam D Timmis (UK)
James D Thomas (USA)
Eric Topol (USA)
Dimitris Tousoulis (Greece)
Pavlos K Toutouzas (Greece)
Alec Vahanian (France)
Cees A Visser (Netherlands)
Ludwig K von Segesser
(Switzerland)
Carole A Warnes (USA)
Hugh Watkins (UK)
Gary Webb (Canada)
Sylvan Lee Weinberg (USA)
Harvey D White (New Zealand)
Neil Wilson (UK)
Junichi Yoshikawa (Japan)
Editor: *British Medical
Journal*

Instructions to authors

Full instructions are available online at www.heartjnl.com/misc/fora.shtml

If you do not have web access please contact the editorial office:
Heart

9 Fitzroy Square

London W1T 5HW, UK

Telephone +44 (0) 20 7383 4006

Fax +44 (0) 20 7388 0323

Email heartjournal@bmjgroup.com

Subscription information

See inside back cover

Copyright

© 2003 BMJ Publishing Group and British Cardiac Society. All rights reserved; no part of this publication may be reproduced, stored in a retrieval system, or transmitted in any form or by any means, electronic, mechanical, photocopying, recording, or otherwise without prior permission

Authors are required to grant *Heart* an exclusive licence to publish; further details available online at www.heartjnl.com/misc/fora.shtml

• *Heart* is published by BMJ Publishing Group and printed in UK on acid free paper by Stephens and George Magazines Limited, Merthyr Tydfil

• Periodicals postage paid, Rahway, NJ. Postmaster: send address changes to: *Heart*, c/o Mercury Airfreight International Ltd, 365 Blair Road, Avenel, NJ 07001, USA



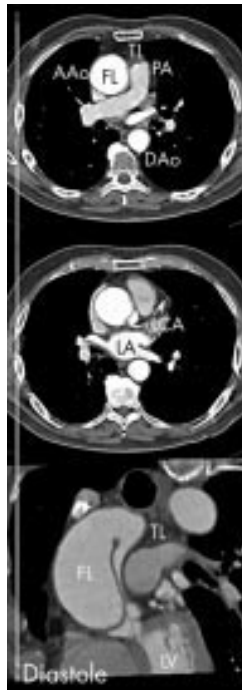

See p 970



www.publicationethics.org.uk

This journal is a member of and subscribes to the principles of the Committee on Publication Ethics

Editorials

- 961 The elusive link between stenosis severity and prognosis in stable ischaemic heart disease
F Crea, G A Lanza
- 963 Minor renal dysfunction: an emerging independent cardiovascular risk factor
E Ritz
- 965 Bicuspid aortic valve and coarctation: two villains part of a diffuse problem
C A Warnes
- 967 Revascularisation for acute coronary syndromes: PCI or CABG?
J Gunn, D P Taggart
- 971 Ultrasound stethoscopy: a renaissance of the physical examination?
J R T C Roelandt
- 974 Apical ballooning of the left ventricle: a distinct entity?
Y Abe, M Kondo
- 977 Contemporary considerations for risk stratification, sudden death and prevention in hypertrophic cardiomyopathy
B J Maron

New features

- 979 Cased based learning on the web
R Hall
- 980 Heart mini-symposia
I A Simpson, R Hall

Mini-symposium

- 980 Coronary microembolisation: introduction
G Heusch
- 981 Pathophysiology of coronary microembolisation
G Heusch, R Schulz
- 983 Pathology of coronary microembolisation and no reflow
E Falk, L Thuesen
- 986 Spontaneous and interventional coronary microembolisation
R Erbel
- 990 Embolic protection devices
G Sangiorgi, A Colombo

Review

- 993 Inflammatory and thrombotic mechanisms in coronary atherosclerosis
D Tousoulis, G Davies, C Stefanadis, P Toutouzas, J A Ambrose

Cardiovascular medicine

- 998 Body surface mapping improves early diagnosis of acute myocardial infarction in patients with chest pain and left bundle branch block
S J Maynard, I B A Menown, G Manoharan, J Allen, J McC Anderson, A A J Adgey
- 1003 Creatinine clearance and adverse hospital outcomes in patients with acute coronary syndromes: findings from the global registry of acute coronary events (GRACE)
J J Santopinto, K A A Fox, R J Goldberg, A Budaj, G Piñero, A Avezum, D Gulba, J Esteban, J M Gore, J Johnson, E P Gurfinkel, on behalf of the GRACE Investigators
- 1009 Prognostic and clinical correlates of angiographically diffuse non-obstructive coronary lesions
R Bigi, L Cortigiani, P Colombo, A Desideri, J J Bax, O Parodi

- 1014 Portable spectral Doppler echocardiographic device: overcoming limitations *J Quiles, M Á García-Fernández, P B Almeida, E Pérez-David, J Bermejo, M Moreno, P Avanzas*
- 1019 Cardiovascular risk factors in patients with aortic stenosis predict prevalence of coronary artery disease but not of aortic stenosis: an angiographic pair matched case-control study *J R Ortlepp, F Schmitz, T Bozoglu, P Hanrath, R Hoffmann*
- 1023 The prevalence of haemochromatosis gene mutations in the West of Scotland and their relation to ischaemic heart disease *S Campbell, D K George, S D Robb, R Spooner, T A McDonagh, H J Dargie, P R Mills*
- 1027 Apical ballooning of the left ventricle: first series in white patients *W J R Desmet, B F M Adriaenssens, J A Y Dens*
- 1032 Comparison of monophasic and biphasic shocks for transthoracic cardioversion of atrial fibrillation *M Scholten, T Szili-Torok, P Klootwijk, L Jordaens*
- 1035 Ablate and pace revisited: long term survival and predictors of permanent atrial fibrillation *A Queiroga, H J Marshall, M Clune, M D Gammage*
- 1039 Usefulness of myocardial perfusion SPECT in patients with left bundle branch block and previous myocardial infarction *J Candell-Riera, G Oller-Martínez, O Pereztol-Valdés, J Castell-Conesa, S Aguadé-Bruix, M Soler-Peter, M Simó, C Santana-Boado, J Soler-Soler*

Interventional cardiology and surgery

- 1043 Continued improvement of clinical outcome and cost effectiveness following intravascular ultrasound guided PCI: insights from a prospective, randomised study *A L Gaster, U Slothuus Skjoldborg, J Larsen, L Korsholm, C von Birgelen, S Jensen, P Thayssen, K E Pedersen, T H Haghfelt*
- 1050 Clinical and angiographic outcome of directional atherectomy followed by stent implantation in de novo lesions located at the ostium of the left anterior descending coronary artery *F Airolidi, C Di Mario, G Stankovic, C Briguori, M Carlino, A Chieffo, F Liistro, M Montorfano, P Pagnotta, V Spanos, D Tavano, A Colombo*
- 1055 Incidence of embolism and paravalvar leak after St Jude Silzone valve implantation: experience from the Cardiff Embolic Risk Factor Study *A Ionescu, N Payne, A G Fraser, J Giddings, G L Grunkemeier, E G Butchart*

- 1062 Socioeconomic deprivation is a predictor of poor postoperative cardiovascular outcomes in patients undergoing coronary artery bypass grafting *F C Taylor, R Ascione, K Rees, P Narayan, G D Angelini*



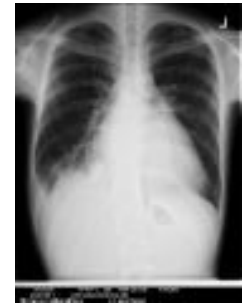

See p 1066

Congenital heart disease

- 1067 Low pressure giant pulmonary artery aneurysms in the adult: natural history and management strategies *G R Veldtman, J A Dearani, C A Warnes*
- 1071 Tricuspid regurgitation in the diagnosis of chromosomal anomalies in the fetus at 11–14 weeks of gestation *I C Huggon, D B DeFigueiredo, L D Allan*
- 1074 Aortic valve and aortic arch pathology after coarctation repair *J W Roos-Hesselink, B E Schölzel, R J Heijdra, S E C Spitaels, F J Meijboom, E Boersma, A J J C Bogers, M L Simoons*

Basic research

- 1078 On-line detection of cholesterol and calcification by catheter based Raman spectroscopy in human atherosclerotic plaque ex vivo *S W E van de Poll, K Kastelijn, T C Bakker Schut, C Strijder, G Pasterkamp, G J Puppels, A van der Laarse*

Scientific letters

- 1083 International comparison of mortality rates in patients with non-ST elevation acute coronary events *E P Gurfinkel, G Bozovich, B Mautner*
- 1085 Safety and potential benefits of low dose diamorphine during exercise in patients with chronic heart failure *S G Williams, D J Wright, P Marshall, A Reese, B-H Tzeng, A J S Coats, L-B Tan*
- 1087 Restrictive transmitral filling patterns predict improvements in left ventricular function after biventricular pacing *R Thaman, R T Murphy, S Firoozi, S M Hamid, J R Gimeno, B Sachdev, V Paul, E Rowland, M P Frenneaux, P M Elliott*
- 1089 Diagnostic accuracy of a new shorter dobutamine infusion protocol in stress echocardiography *J A San Román, A Serrador, J R Ortega, A Medina, F Fernández-Avilés*
- 1091 Comparison of radiofrequency versus cryotherapy catheter ablation of septal accessory pathways *G P Kimman, T Szili-Torok, D A M J Theuns, J C Res, M F Scholten, L J Jordaens*
- 1093 Platelet activation, haemorheology and thrombogenesis in acute atrial fibrillation: a comparison with permanent atrial fibrillation *S Kamath, A D Blann, B S P Chin, G Y H Lip*

.....		985	Electronic pages
Education in Heart		989	Images in cardiology: Significant inducible perfusion abnormality in an asymptomatic patient with hypertrophic cardiomyopathy demonstrated by radionuclide myocardial perfusion imaging <i>C Y Loong, E Reyes, S R Underwood</i>
979	Learning on the web—Case 1: Syncope and palpitation in a patient following aortic valve replacement <i>R Hall, M Earley</i>		
1096	Practical aspects of the management of pericardial disease <i>B Maisch, A D Ristić</i>		
1104	Cardiac and vascular pathophysiology in hypertension <i>J Mayet, A Hughes</i>	1008	From BMJ Journals: Observational study of prehospital delays in patients with chest pain <i>T Hitchcock, F Rossouw, D McCoubrie, S Meek</i>
1110	Development of the heart: (3) Formation of the ventricular outflow tracts, arterial valves, and intrapericardial arterial trunks <i>R H Anderson, S Webb, N A Brown, W Lamers, A Moorman</i>	1013	Images in cardiology: Should you remove an implantable loop recorder after the diagnosis is made? <i>M D Sosin, P J Cadigan, D L Connolly</i>
.....		1018	Electronic pages
JournalScan		1022	Images in cardiology: Synergistic anticoagulation and transoesophageal echocardiographic surveillance for persistent left atrial appendage thrombus <i>A R J Mitchell, J Timperley, A P Banning</i>
1119	Cardiovascular highlights from non-cardiology journals		
.....		1031	Images in cardiology: Direct percutaneous left ventricular puncture <i>P L Sanchez, E Pomerantsev, I F Palacios</i>
Electronic pages		1049	Images in cardiology: Intermittent opening of a mitral valve tilting disc prosthesis 23 years after implantation caused by circumferential pannus <i>S N Doshi, S K Sharma, M Been</i>
e24	Emergency coronary stenting of unprotected critical left main coronary artery stenosis in acute myocardial infarction and cardiogenic shock <i>H McArdle, M Bhandari, J Kovac</i>	1061	Images in cardiology: Transoesophageal echocardiography imaging of a large left atrium thrombus: a two and a half year follow up <i>D Chrissos, C Loupa, P Antonatos</i>
e25	Successful brachytherapy of coronary vasospasm <i>T Chatterjee, P D Juelke, P Thum, P Erne</i>	1066	Images in cardiology: Rheumatic carditis in an 18 year old man <i>R van Kimmenade, J P Smedema, R J van Suylen</i>
.....		1070	Images in cardiology: Suspected bilateral renal artery stenosis <i>P-Y Lee, W Ng, W-H Chen</i>
Miscellanea		1077	Images in cardiology: Myocardial infarction with myocardial rupture <i>Q H Ly, R Lebeau</i>
964	From BMJ Journals: Identifying long QT syndrome using genotypic-phenotypic correlations is a life saver	1082	Web Top 10
970	Images in cardiology: The dynamics of an ascending aorta dissection by 16 row multislice computed tomography <i>F Cademartiri, K Nieman, N R Mollet</i>	1095	From BMJ Journals: Controlling CVD in older British women spells a heavy workload
973	Images in cardiology: Percutaneous balloon fenestration of the intimal flap for management of limb threatening ischaemia in acute aortic dissection <i>H Eggebrecht, D Baumgart, O Dirsch, R Erbel</i>	1120	Images in cardiology: A rare cause of coronary obstruction and angina pectoris <i>T Peikert, S Goetze, S Ghaffari</i>
976	Images in cardiology: Congenitally corrected transposition of the great arteries (L transposition) <i>S M Deepak, M Royle, G K Goode</i>		
985	Images in cardiology: Long term warfarin associated with bilateral blindness in a patient with atrial fibrillation and macular degeneration <i>T Ung, M James, R H Gray</i>		